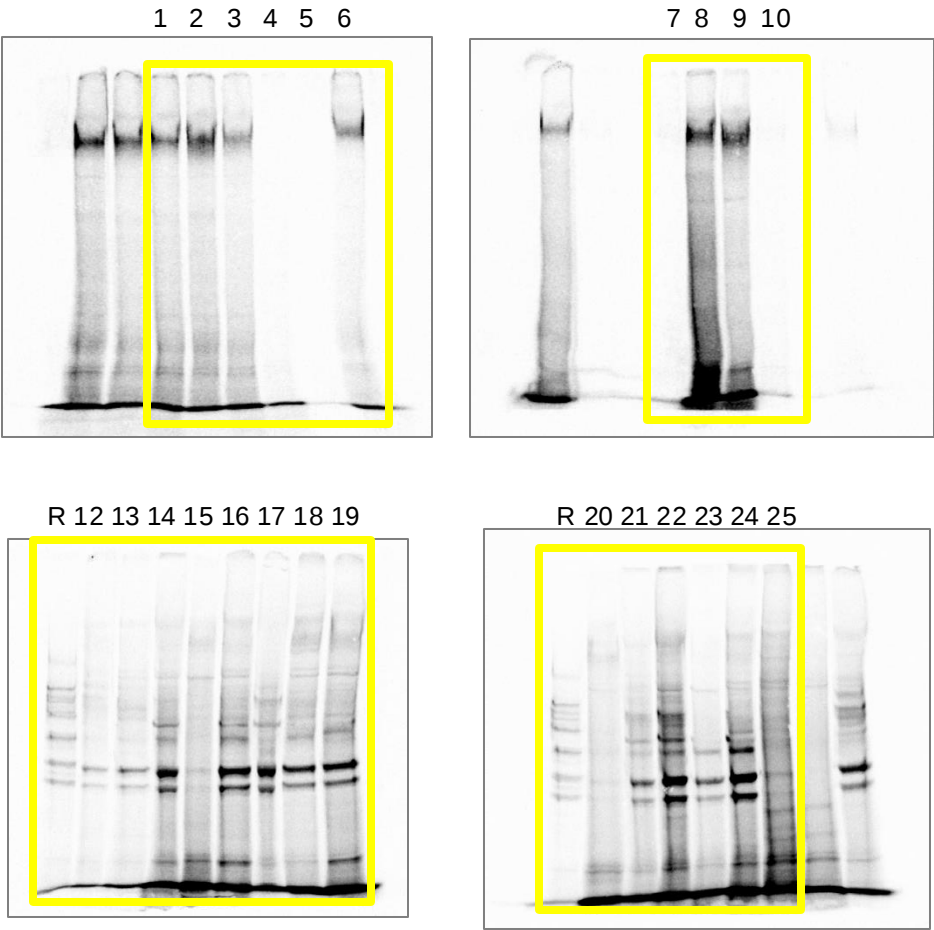
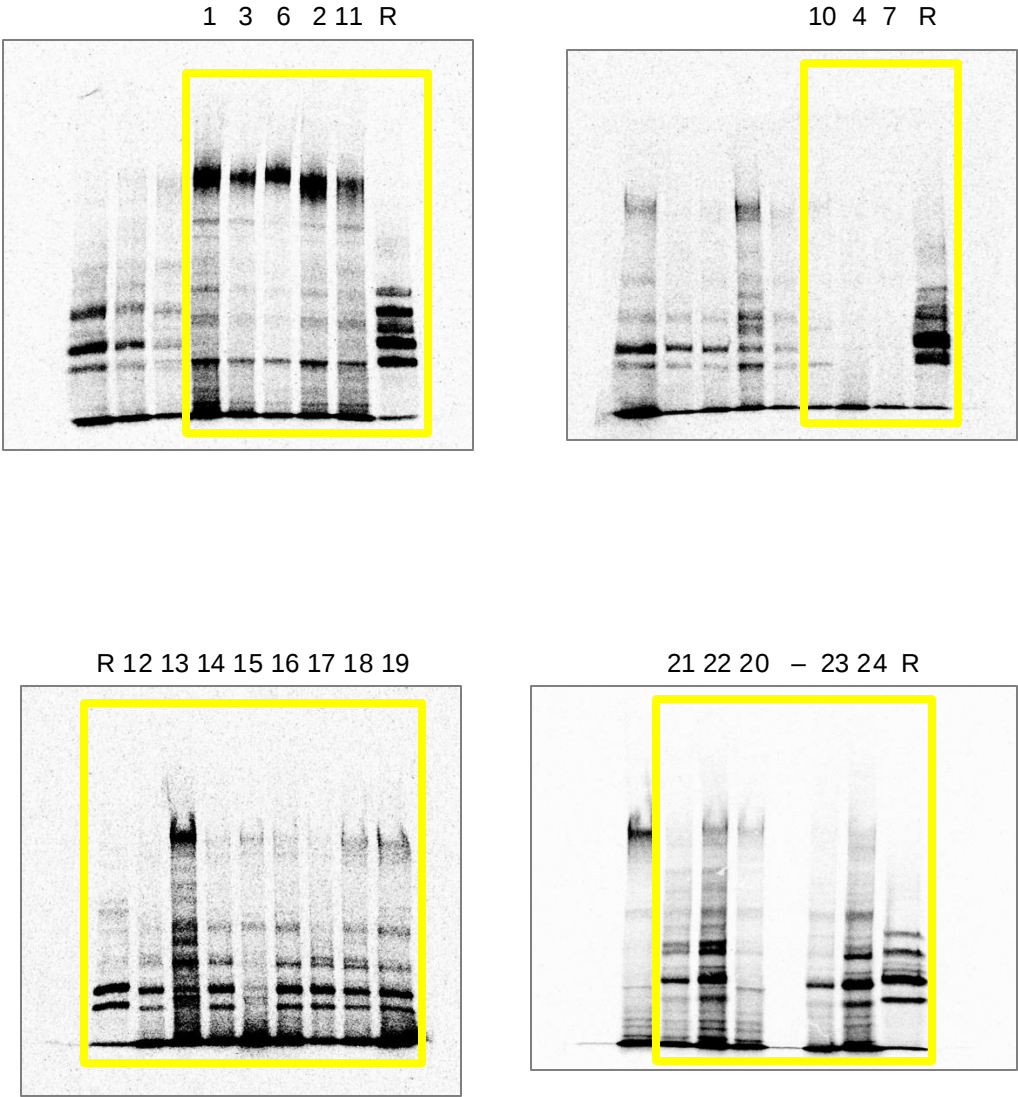
E Cranial cruciate ligament
 Healthy Ruptured



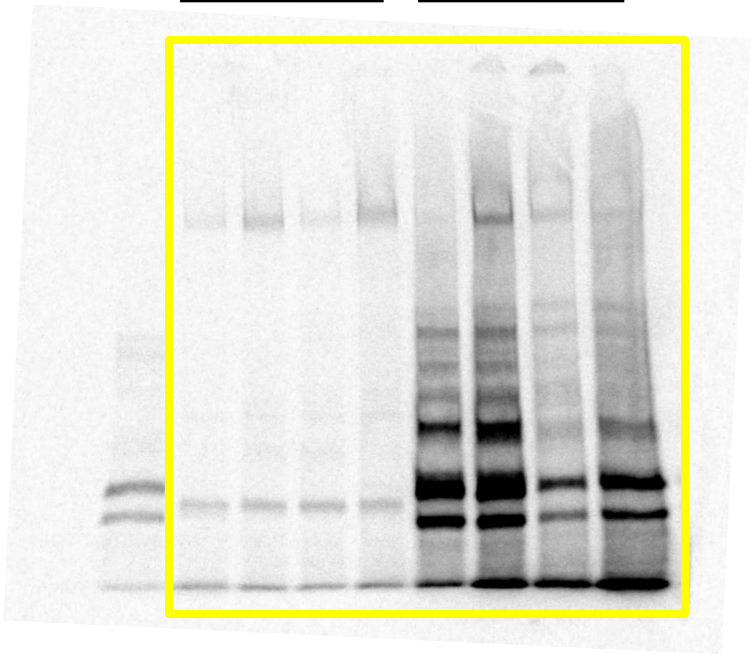

F Equine SDFT, age (yrs)
R <0 1 6 8 12 14 18 21



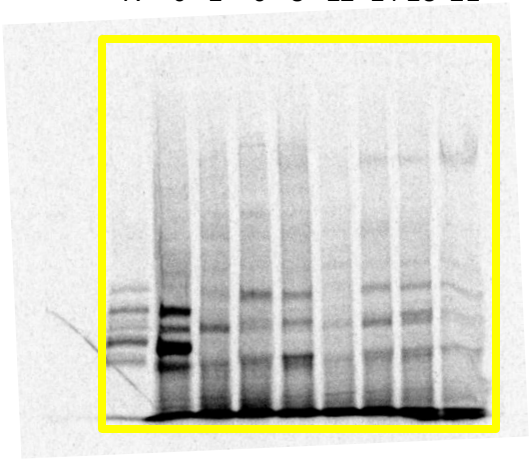

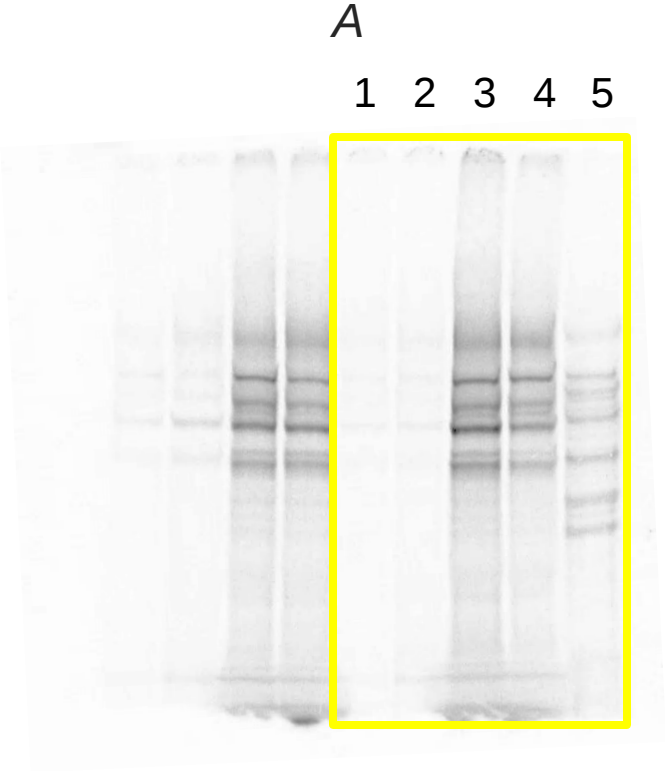

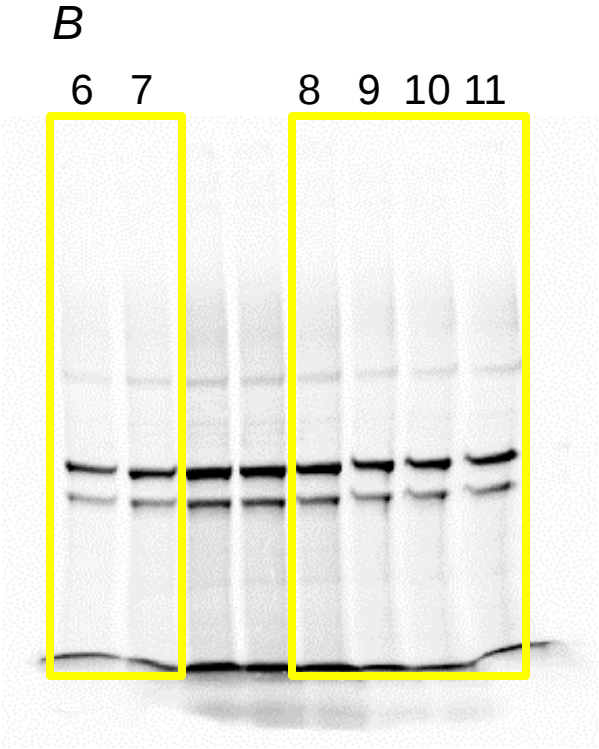

C

12 13



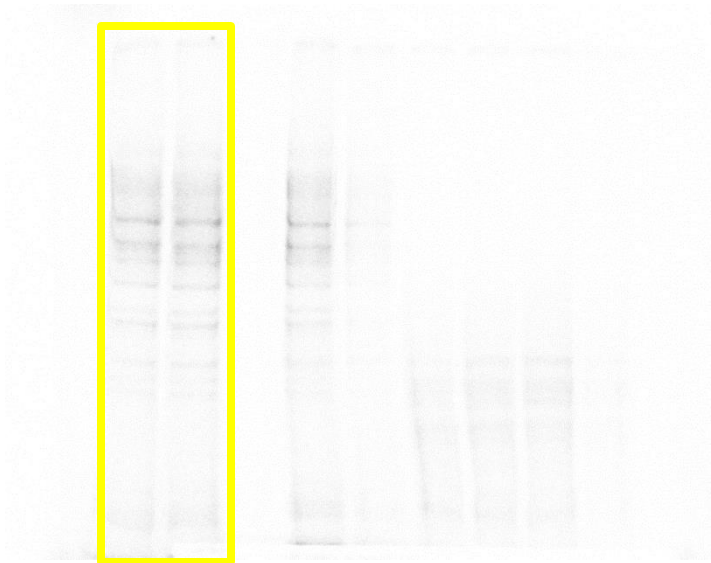

14 15



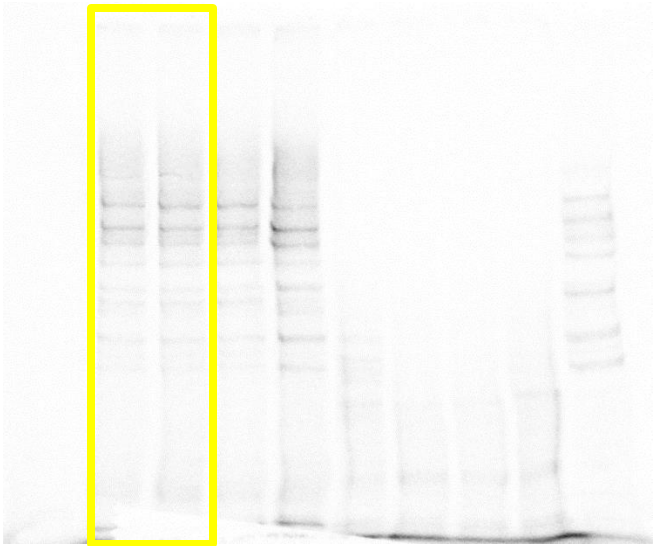

16 17

